PHOTOGRAPHS OF THE EUT

#1:

right ear

Left ear





#2:





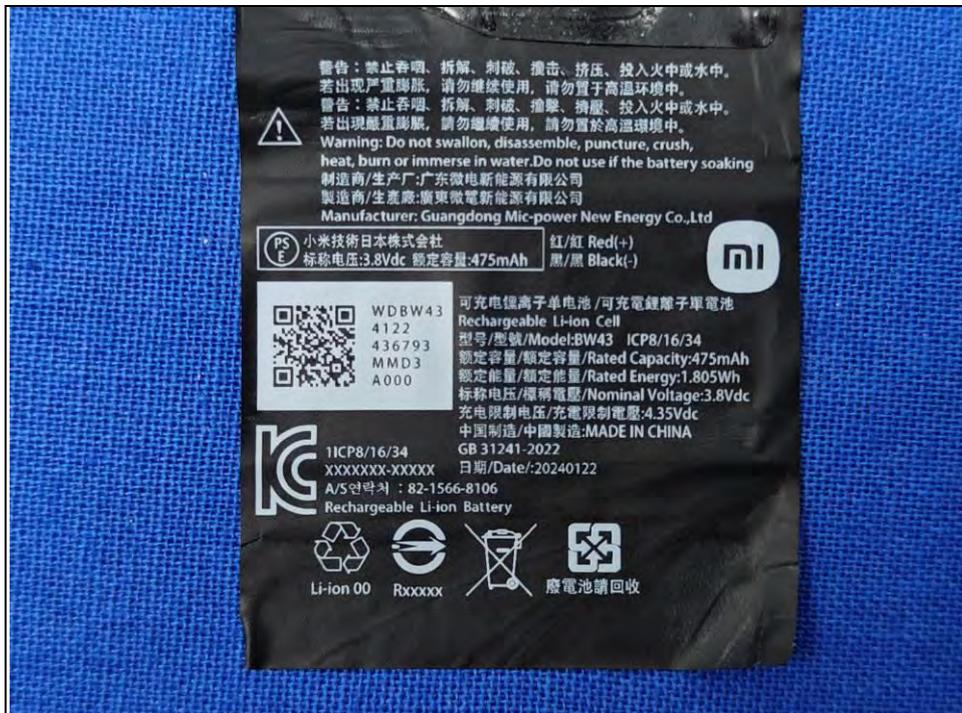

right ear







Left ear

